

- Sinus rhythm



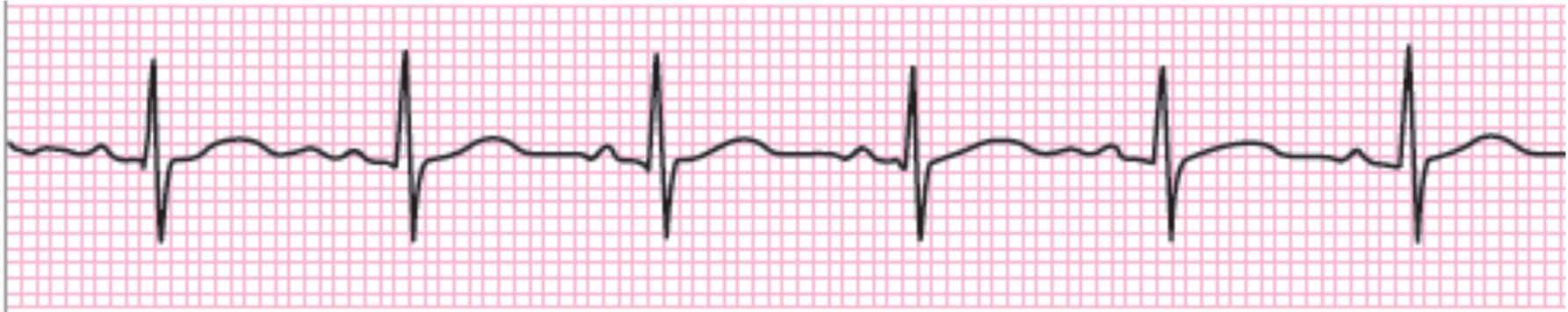

- Normal P wave axis and morphology
- Atrial rate is 60–100 BPM and regular (PP interval varies by < 160 msec or < 10%)